El neumomediastino, una complicación rara de Pneumocystis Jirovecii

Pneumomediastinum, a rare complication of Pneumocystis Jirovecii

Daniela Neto¹, Jorge Cotter²

Galicia Clínica | Sociedade Galega de Medicina Interna

- ¹ Internal Medicine Department. Hospital da Senhora da Oliveira. Guimarães (Portugal)
- ² Internal Medicine Department. Hospital da Senhora da Oliveira. Guimarães (Portugal)

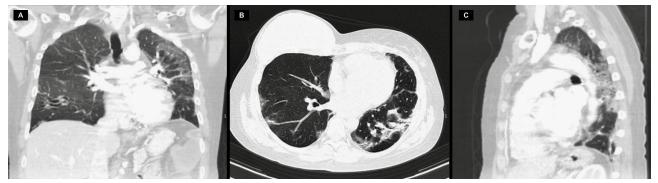

Panel A. CT scan showed irregular densifications in ground glass bilaterally and multifocal consolidates with subpleural bands

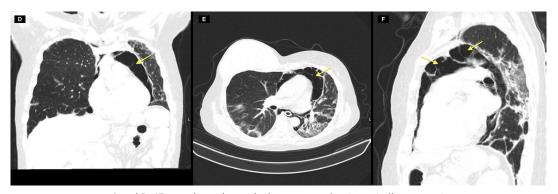

Panel B. CT scan showed a marked pneumomediastinum (yellow arrows)

A 39-year-old woman immunosuppressed after a bone marrow transplant due to Hodgkin's lymphoma with cure criteria but on corticotherapy for graft-versus-host disease with skin affectation and invasive ductal carcinoma of the right breast under hormone therapy.

Clinically she presented with dyspnea. Laboratory workup on admission ABG PH 7.441/PCO2 37.2/PaO2 69.1 with oxygen therapy at 1 liters/minute per nasal cannula, WBC 17× 109/L, LDH 300 U/L. Respiratory viral panel is negative, *Legionella* urine antigen and *streptococcus pneumoniae* urine antigen are negative. Computed Tomography (CT) of the chest with "irregular densifications in ground glass bilaterally and multifocal consolidates with subpleural bands" (Panel A: figure A, B and C).

She is admitted to the hospital for suspected opportunistic infection vs host disease with lung involvement.

The etiologic study showed positive *Pneumocystis Jirovecii* PCR, a diagnosis of *Pneumocystis Jirovecii* Pneumonia was made and antibiotic

therapy with trimetropin-sulfamethoxazole was initiated. On the 15th day of hospitalization due to clinical worsening he had a repeat CT scan of the chest that showed "a marked *pneumomediastinum*" (Panel B: figure D, E and F), the transthoracic echocardiogram excluded compression of the cardiac cavities. *Pneumomediastinum* is described as a rare complication of *Jirovecii* infection, may occur at any stage of *Pneumocystis jirovecii* infection. The mortality associated with this complication is high (about 50%).¹

In this case, treatment was conservative with supplemental oxygen therapy, initially at 4 liters/minute with progressive decrease and gradual improvement of pneumomediastinum.

CONFLICT OF INTEREST

The authors declare that they have no conflict of interests.

SOURCE OF FUNDING

This research had no funding sources.

ETHICAL ASPECTS

All participants submitted a consent form to be included in this study.

REFERENCES

1. Cheng WL, Ko WC, Lee NY, Chang CM, Lee CC, Li MC, et al. Pneumomediastinum in Patients with AIDS: a Case Report and Literature Review. Int J Infect Dis. 2014;22:31-4.

Correspondencia: danielasIneto@live.com.pt Cómo citar este artículo: Neto D, Cotter J

El neumomediastino, una complicación rara de *Pneumocystis Jirovecii*. Galicia Clin 2023; 84-2: 45. Recibido: 21/07/2022 ; Aceptado: 17/08/2022 // https://doi.org/10.22546/69/2919